Hypothesis

Is the Frontal Lobe the Primary Target of SARS-CoV-2?

Sofia Toniolo^{a,*}, Francesco Di Lorenzo^{b,c}, Marta Scarioni^{d,e}, Kristian Steen Frederiksen^{f,1} and Flavio Nobili^{g,h,1} ^aCognitive Neurology Group, Nuffield Department of Clinical Neurosciences and Department of Experimental Psychology, University of Oxford, Oxford, UK ^bClinical Imaging Sciences Centre, Brighton and Sussex Medical School, Brighton, UK ^cNon-invasive Brain Stimulation Unit, IRCCS Fondazione Santa Lucia, Rome, Italy ^dDepartment of Neurology, Amsterdam University Medical Centers, Location VUmc, Alzheimer Center, Amsterdam, The Netherlands ^eDepartment of Pathology, Amsterdam University Medical Centers, Location VUmc, Amsterdam Neuroscience, Amsterdam, The Netherlands ^fDanish Dementia Research Centre, Department of Neurology, Rigshospitalet, University of Copenhagen, Copenhagen, Denmark ^gNeurology Clinic, IRCCS Ospedale Policlinico San Martino, Genoa, Italy ^hDepartment of Neuroscience (DINOGMI), University of Genoa, Genoa, Italy

Accepted 19 February 2021 Pre-press 7 March 2021

Abstract. Acute delirium and other neuropsychiatric symptoms have frequently been reported in COVID-19 patients and are variably referred to as acute encephalopathy, COVID-19 encephalopathy, SARS-CoV-2 encephalitis, or steroid-responsive encephalitis. COVID-19 specific biomarkers of cognitive impairment are currently lacking, but there is some evidence that SARS-CoV-2 could preferentially and directly target the frontal lobes, as suggested by behavioral and dysexecutive symptoms, fronto-temporal hypoperfusion on MRI, EEG slowing in frontal regions, and frontal hypometabolism on ¹⁸F-FDG-PET imaging. We suggest that an inflammatory parainfectious process targeting preferentially the frontal lobes (and/or frontal networks) could be the underlying cause of these shared clinical, neurophysiological, and imaging findings in COVID-19 patients. We explore the biological mechanisms and the clinical biomarkers that might underlie such disruption of frontal circuits and highlight the need of standardized diagnostic procedures to be applied when investigating patients with these clinical findings. We also suggest the use of a unique label, to increase comparability across studies.

Keywords: Biomarkers, COVID-19, delirium, frontal lobe, SARS-CoV-2

INTRODUCTION

Acute delirium and other neuropsychiatric symptoms have frequently been reported in COVID-19 patients, either along the disease course or as first symptoms [1]. This clinical presentation has variably been referred to as acute encephalopathy, COVID-19 encephalopathy, SARS-CoV-2 encephalitis, or steroid-responsive encephalitis [2–4]. The different terminology used reflects the relative lack of identified and consistent pathognomonic findings, such as neuropathological, biochemical, and imaging biomarkers. However, by inconsistently conceptualizing

¹These authors contributed equally to this work.

^{*}Correspondence to: Sofia Toniolo, MD, Nuffield Department of Clinical Neurosciences, University of Oxford, New Radcliffe House, 1st Floor, OX2 6GG Oxford, UK. Tel.: +44 01865 271310; E-mail: sofia.toniolo@ndcn.ox.ac.uk.

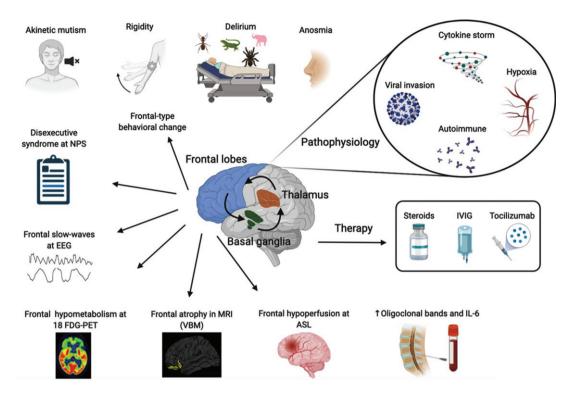

Fig. 1. Overview of the pathophysiological mechanisms, symptoms, biomarkers of frontal lobe encephalopathy and therapy in COVID-19 patients. NPS, neuropsychological tests; EEG, electroencephalogram; 18 FDG-PET, positron emission tomography with F-18 fluo-rodeoxyglucose; MRI, magnetic resonance imaging with voxel-based morphometry; ASL, arterial spin labeling; IL-6, interleukin 6; IVIG, intravenous immunoglobulins. Made in ©BioRender - biorender.com.

the pathogenesis of similar presentations using proteiform labels, we risk missing the big picture of a common shared neurobiological entity. It is important to search for common and shared clinical and imaging data that could improve the management of patients suffering for these complications of COVID-19 infection. Indeed, given the high percentages of COVID-19 patients with acute delirium, and poor shared COVID-19 biomarkers and diagnostic protocols, we are in need of a unifying model, to increase comparability across studies. This hypothesis proposes a re-thinking of these discrete subtypes, in light of common biological findings, which point toward a selective vulnerability of the frontal lobes to SARS-CoV-2 infection.

CLINICAL EVIDENCE

As reported both in case series and large cohort studies [2–4], delirium and frontal-type behavioral changes have often been described in COVID-19 patients; notably these symptoms can be associated with motor signs, such as corticospinal signs,

myoclonus, rigidity, and akinetic mutism (Fig. 1, Table 1). Furthermore, cognitive impairment with prominent decline in executive functions has been reported in COVID-19 patients, either in the acute phase, or at discharge, and correlates with COVID-19 disease severity and use of mechanical ventilation [2, 5, 6]. Presence of inflammatory markers in serum and/or cerebrospinal fluid (CSF), such as increased interleukin 6 (IL-6), IL-8, or oligoclonal bands, have been reported by several groups in association to this clinical phenotype [2-4, 7]. Frontal abnormalities on electroencephalography (EEG), including slowwaves and slowing-down of the background rhythm or epileptiform discharges, are present in one-third of COVID-19 patients and have been proposed as an EEG biomarker for COVID-19 encephalopathy [8]. In these patients, brain imaging using magnetic resonance imaging (MRI) may be unremarkable or show signs of frontotemporal hypoperfusion with arterial spin labeling [2, 3]. Also, frontal hypometabolism on positron emission tomography with F-18 fluorodeoxyglucose (FDG-PET) has been found in COVID-19 patients with acute frontal-type behavioral changes [9, 10], as well as in patients without

Study	Ν	Age	Clinical symptoms	Brain imaging (MRI)	CSF / serum	EEG	FDG-PET	Treatment	Outcome	Nomenclature
Helms et al. 2020 [3]	140	62	89/118 corticospinal tract signs and frontal release sign	17/28 subarachnoid spaces enhancement, 8/28 WM abnormalities, 17/26 hypo perfusion	7/25 elevated IL-6, 13/25 matched oligoclonal bands	26/42 diffuse slow activity, 11/42 frontal slow activity	n/a	MV, oxygen, Midazolam, Propofol, Surfentanil	19/118 death	COVID-19 encephalopathy
Helms et al. 2020 [2]	58	63	14/39 dysexecutive syndrome, 40/58 agitation, 39/59 corticospinal tract signs and clonus	8/13 leptomeningeal spaces enhancement, 11/11 bilateral frontotemporal hypoperfusion	2/7 matched oligoclonal bands	1/8 diffuse bifrontal slow activity	n/a	MV, oxygen, Midazolam, Propofol, Surfentanil	15/35 dysexecutive syndrome at discharge, death	Encephalopathy
Cani et al. 2020 [9]	1	77	Akinetic mutism, frontal release signs, myoclonus, absence of goal directed behavior	Small vessel disease	Elevated IL-6 and IL-8	Generalized, especially frontal, slow activity	Frontal hypometabolism	Methylprednisolone 60 mg	Normalization of symptoms and EEG	Frontal encephalopathy
Pilotto et al. 2020 [4]	1	60	Akinetic mutism, frontal release signs	Normal	Increased IL-6, IL-8, TNF-α and β2- microglobulin	Generalized slowing	n/a	Methylprednisolone 1 gr/Kg	Normalization of symptoms and EEG	Steroid- responsive encephalitis
Delorme et al. 2020 [10]	4	72, 66, 60, 69	 4/4 frontal lobe syndrome, 2/4 psychomotor agitation, 1/4 psychomotor slowing, 1/4 myoclonus, 2/4 anosmia, 2/4 cerebellar syndrome, 1/4 psychiatric symptoms, 1/4 status epilepticus 	1/4 normal, 1/4 right orbitofrontal WM hyperintensity, 1/4 small vessel disease, 1/4 mesial sclerosis	2/4 elevated IL-6	2/4 periodic discharges in the frontal lobe, 1/4 slow activity, 2/4 normal	4/4 frontal hypometabolism, 4/4 cerebellar hypermetabolism, 2/4 posterior associative cortex hypometabolism, 2/4 striatal hypometabolism, 1/4 left parieto-temporal hypometabolism	3/4 steroids, 2 mg/kg or 1 gr/kg 2/4 IVIG 2 g/kg 3/4 oxygen, 1/4 MV	Normalization of symptoms	COVID-19- related encephalopathy
Muccioli et al. 2020 [23]	1	47	Attention deficits, expressive aphasia, agitation, confusion, frontal headache	WM periventricular hyperintensity in parietal cortex and posteriorly	Elevated CRP and IL-6, oligoclonal bands	Global slowing and frontal sharp waves	n/a	Oxygen, Tocilizumab	Normalization of symptoms and EEG	COVID-19- related encephalopathy
Pilotto et al. 2021 [7]	13	65	Confusion, agitation, behavioral changes, dysarthria, akinetic mutism	10/13 normal, 3/13 WM hyperintensity in frontotemporal, temporoparietal or temporal lobes and pulvinar	Increased IL-8, IL-6, TNF-α, β2- microglobulin and glial markers (GFAP, sTREM-2, YKL-40)	10/13 slow waves in frontal regions, 3/13 focal epileptic discharges	n/a	Steroids, IVIG	4/13 death, 5/13 spontaneous recovery, 4/13 improved after steroids	SARS-CoV-2 encephalitis

Table 1 Overview of the studies

N, number of patients; MV, mechanical ventilation; WM, white matter; EEG, electroencephalogram; CRP, C-reactive protein; IVIG, intravenous immunoglobulin.

acute delirium, but with symptoms such as anosmia or ageusia [11, 12]. In several cases, counteracting inflammation with steroids, IVIG, or Tocilizumab has resulted in normalizations of symptoms and EEG findings in patients with acute delirium and biomarkers of frontal dysfunction [4, 9, 10, 23].

Even if heterogeneity of clinical presentations has been reported, there are several features that are striking in their commonality across these cases [14]. We hypothesize that the relative association of these findings could point toward a common pathophysiological mechanism, and these cases could possibly belong to the same nosological entity. The combination of the abovementioned data suggests a vulnerability of the frontal lobe or, at least, of the frontal hubs of cortical-subcortical networks to SARS-CoV-2 infection. This would be in keeping with a disruption of fronto-striato-thalamo-cortical circuits seen generally in akinetic mutism [15]. Indeed, the main hubs involved in akinetic mutism are the prefrontal cortex, the thalamus, and the striatum, where ACE-2 receptors, the major entry route for SARS-CoV-2, are preferentially expressed [15–17]. Neuropathological data suggest that these regions might be affected by SARS-CoV-2, albeit a lower concentration of cytotoxic T lymphocytes can be detected in the frontal lobes and basal ganglia if compared to the brainstem, one of the key targets of SARS-CoV-2 [18]. An acute inflammatory encephalopathy presenting as malignant catatonia in a COVID-19 patient, with involvement of the striatum, has been reported [19], further suggesting a vulnerability of this circuitry to COVID-19 infection.

PATHOPHYSIOLOGICAL THEORIES

The high prevalence of COVID-19 neurological symptoms highlights the potential neurotropism and neurovirulence of SARS-CoV-2, as seen with other neurotropic human coronaviruses [20]. However, there is still debate regarding their putative underlying mechanisms and different theories have been put forward.

The first hypothesis is that these symptoms are driven by cytokine-mediated neurotoxicity. It has been suggested that COVID-19 patients could develop a form of cytokine-mediated neuroinflammatory encephalopathy, the immune effector cell– associated neurotoxicity syndrome (ICANS), due to the massive cytokine storm induced by COVID-19 systemic infection [13]. ICANS is a neuropsychiatric syndrome that may include frontal-type changes, such as confusion, short-term memory impairment, expressive deficits, and behavior disturbances including impulsivity, emotional lability, abulia, or akinetic mutism as clinical phenotype [13, 21, 22].

A second theory is that this syndrome is driven by an autoimmune process. The presence of oligoclonal bands and the strong response to immunomodulatory treatments might support its dysimmune origin [4, 23]. The few neuropathological studies in COVID-19 patients available at the present time support this theory, as they show signs of neuroinflammation [18]. Indeed, the pattern of activated microglia seems reminiscent of autoimmune encephalitis rather than direct central nervous system (CNS) damage caused by the virus [18]. An inflammatory process could be in keeping with increased levels of glial markers, including fibrillary acidic protein (GFAP), sTREM-2, and YKL-40, found in COVID-19 patients in plasma and in the brain [7, 18, 24]. COVID-19 encephalitis presenting as Acute Disseminated Encephalomyelitis (ADEM) or limbic encephalitis have also been reported, suggesting a possible, though rarer, autoimmune mechanism [25-27]. Vascular involvement as intracerebral endotheliitis has also been extensively described, resembling vasculitic changes caused by SARS-CoV-2 in lungs, skin, and across the body [25, 28, 291.

A third proposition postulates a primary invasion of the CNS. Even though positivity for SARS-CoV-2 on PCR in the CSF is relatively rare, SARS-CoV-2 RNA can be detected in the frontal lobes in these patients [18, 30], probably through invasion of the olfactory bulb, with spreading to the anterior cingulate and basal forebrain. The involvement of these structures could potentially explain the presence of frontal symptoms, and particularly an akinetic mutism presentation [15].

Another proposed pathogenic mechanism is hypoxia. Acute respiratory distress syndrome (ARDS) is able to induce hypoxia, that in turn would produce a hypoxic encephalopathy, especially in older patients with high vulnerability to oxidative stress. Frontal lobe abnormalities secondary to hypoxia have been described in patients who received mechanical ventilation [31]. However, not all the patients with SARS-CoV-2 patients who have developed these encephalopathic symptoms were admitted to intensive care units (ICU) and received invasive mechanical ventilation, and therefore could not be the only causative explanation. Moreover, the neuropathological findings in COVID-19 patients show a widespread neuroinflammatory pattern, while a pure hypoxic ischemic injury is the hallmark of patients with delirium admitted to ICU and treated with mechanical ventilation for other causes rather than COVID-19 infection [31].

These models are not mutually exclusive, and an invasion, even minimal, of the virus in the CNS, might induce mild reactive neuropathological changes that would make, selectively, neurons more vulnerable to a systemic cytokine storm, causing increased oxygen free radicals, and eventually leading to neuronal dysfunction and death.

CONCLUSION

We suggest that an inflammatory parainfectious process targeting preferentially the frontal lobes (and/or frontal networks) could be the underlying cause of these shared clinical, neurophysiological, and imaging findings in COVID-19 patients. Indeed, this constellation of findings seems specific for SARS-CoV-2 as it has not been described in other viral infections, such as influenza A (H1N1), where encephalopathy is a rare complication, mostly affecting children, and does not show similar symptoms and imaging features related to a frontal lobe dysfunction [32]. Albeit MERS and SARS-CoV-1 could present with neuropsychiatric symptoms, the limited data available on neuroimaging and biomarkers do not support similar syndromic changes [20].

A larger collection and description of these cases through multicentric studies is needed to understand the clinical and biological biomarkers of this entity as we cannot exclude that only a subset of the patients in each study share the same pathophysiological underpinnings. Standardized diagnostic procedures should be applied when investigating patients with these clinical findings. Neurologists should be part of the multidisciplinary team assessing COVID-19 patients, for early detection and reliable clinical evaluation of COVID-19-related neurological symptoms and signs [33]. When possible, neuropathological investigations should be performed, to allow a better characterization of the macroscopic and microscopic morphological alterations and help in the identification of a common pathophysiological disease substrate. International platforms such as the European Academy of Neurology COVID-19 registry (ENERGY), a large multicentric tool for surveillance of neurological complications in COVID-19 patients, might provide a useful aid for clinical data sharing and large scale studies, which will be essential for understanding this new entity [34]. Moreover, we highly advise to follow established recommendations on how to report neurological manifestations of SARS-CoV-2 infection to help reducing reporting bias [35]. Thus, the use of a unique label is needed to increase comparability across studies, and given that direct CNS damage is not ubiquitous, and its etiology multifactorial, the term COVID-19 associated frontal lobe encephalopathy might be preferred to define SARS-CoV-2 indirect manifestations targeting the frontal lobe.

ACKNOWLEDGMENTS

We would like to thank the Dementia Panel of the EAN (European Academy of Neurology), and their COVID-19 task force for inspiring this work. This research received no specific funding from any agency in the public, commercial, or not-for-profit sectors.

All authors are members of the EAN Dementia and Cognitive Disorders Scientific Panel.

Authors' disclosures available online (https:// www.j-alz.com/manuscript-disclosures/21-0008r1).

REFERENCES

- Cipriani G, Danti S, Nuti A, Carlesi C, Lucetti C, Di Fiorino M (2020) A complication of coronavirus disease 2019: Delirium. *Acta Neurol Belg* 120, 927-932.
- [2] Helms J, Kremer S, Merdji H, Clere-Jehl R, Schenck M, Kummerlen C, Collange O, Boulay C, Fafi-Kremer S, Ohana M, Anheim M, Meziani F (2020) Neurologic features in severe SARS-COV-2 infection. *N Engl J Med* 382, 2268-2270.
- [3] Helms J, Kremer S, Merdji H, Schenck M, Severac F, Clere-Jehl R, Studer A, Radosavljevic M, Kummerlen C, Monnier A, Boulay C, Fafi-Kremer S, Castelain V, Ohana M, Anheim M, Schneider F, Meziani F (2020) Delirium and encephalopathy in severe COVID-19: A cohort analysis of ICU patients. *Crit Care* 24, 491.
- [4] Pilotto A, Odolini S, Masciocchi S, Comelli A, Volonghi I, Gazzina S, Nocivelli S, Pezzini A, Focà E, Caruso A, Leonardi M, Pasolini MP, Gasparotti R, Castelli F, Ashton NJ, Blennow K, Zetterberg H, Padovani A (2020) Steroid-responsive encephalitis in coronavirus disease 2019. Ann Neurol 88, 423-427.
- [5] Beaud V, Crottaz-Herbette S, Dunet V, Vaucher J, Bernard-Valnet R, Du Pasquier R, Bart PA, Clarke S (2020) Pattern of cognitive deficits in severe COVID-19. J Neurol Neurosurg Psychiatry, doi: 10.1136/jnnp-2020-325173
- [6] Hampshire A, Trender W, Chamberlain SR, Jolly A, Grant JE, Patrick F, Mazibuko N, Williams S, Barnby JM, Hellyer P, Mehta MA (2020) Cognitive deficits in people who have recovered from COVID-19 relative to controls: An N=84,285 online study. *medRxiv*, doi:10.1101/2020. 10.20.20215863

- [7] Pilotto A, Masciocchi S, Volonghi I, De Giuli V, Caprioli F, Mariotto S, Ferrari S, Bozzetti S, Imarisio A, Risi B, Premi E, Benussi A, Focà E, Castelli F, Zanusso G, Monaco S, Stefanelli P, Gasparotti R, Zekeridou A, McKeon A, Ashton NJ, Blennov K, Zetterberg H, Padovani A (2021) SARS-CoV-2 encephalitis is a cytokine release syndrome: Evidences from cerebrospinal fluid analyses. *Clin Infect Dis*, doi: 10.1093/cid/ciaa1933
- [8] Antony AR, Haneef Z (2020) Systematic review of EEG findings in 617 patients diagnosed with COVID-19. *Seizure* 83, 234-241.
- [9] Cani I, Barone V, D'Angelo R, Pisani L, Allegri V, Spinardi L, Malpassi P, Fasano L, Rinaldi R, Fanti S, Cortelli P, Guarino M (2020) Frontal encephalopathy related to hyperinflammation in COVID-19. *J Neurol* 268, 16-19.
- [10] Delorme C, Paccoud O, Kas A, Hesters A, Bombois S, Shambrook P, Boullet A, Doukhi D, Le Guennec L, Godefroy N, Maatoug R, Fossati P, Millet B, Navarro V, Bruneteau G, Demeret S, Pourcher V (2020) Covid-19related encephalopathy: A case series with brain FDG-PET/ CT findings. *Eur J Neurol* 27, 2651-2657.
- [11] Guedj E, Million M, Dudouet P, Tissot-Dupont H, Bregeon F, Cammilleri S, Raoult D (2020) 18F-FDG brain PET hypometabolism in post-SARS-CoV-2 infection: Substrate for persistent/delayed disorders? *Eur J Nucl Med Mol Imaging* 48, 592-595.
- [12] Karimi-Galougahi M, Yousefi-Koma A, Bakhshayeshkaram M, Raad N, Haseli S (2020) 18FDG PET/CT scan reveals hypoactive orbitofrontal cortex in anosmia of COVID-19. Acad Radiol 27, 1042-1043.
- [13] Muccioli L, Pensato U, Cani I, Guarino M, Cortelli P, Bisulli F (2020) COVID-19–associated encephalopathy and cytokine-mediated neuroinflammation. *Ann Neurol* 88, 860-861.
- [14] Beach SR, Praschan NC, Hogan C, Dotson S, Merideth F, Kontos N, Fricchione GL, Smith FA (2020) Delirium in COVID-19: A case series and exploration of potential mechanisms for central nervous system involvement. *Gen Hosp Psychiatry* 65, 47-53.
- [15] Arnts H, van Erp WS, Lavrijsen JCM, van Gaal S, Groenewegen HJ, van den Munckhof P (2020) On the pathophysiology and treatment of akinetic mutism. *Neurosci Biobehav Rev* 112, 270-278.
- [16] Lukiw WJ, Pogue A, Hill JM (2020) SARS-CoV-2 infectivity and neurological targets in the brain. *Cell Mol Neurobiol*, doi: 10.1007/s10571-020-00947-7
- [17] Chen R, Wang K, Yu J, Chen Z, Wen C, Xu Z (2021) The spatial and cell-type distribution of SARS-CoV-2 receptor ACE2 in human and mouse brain. *Front Neurol* 11, 573095.
- [18] Matschke J, Lütgehetmann M, Hagel C, Sperhake JP, Schröder AS, Edler C, Mushumba H, Fitzek A, Allweiss L, Dandri M, Dottermusch M, Heinemann A, Pfefferle S, Schwabenland M, Sumner Magruder D, Bonn S, Prinz M, Gerloff C, Püschel K, Krasemann S, Aepfelbacher M, Glatzel M (2020) Neuropathology of patients with COVID-19 in Germany: A post-mortem case series. *Lancet Neurol* 19, 919-929.
- [19] Mulder J, Feresiadou A, Fallmar D, Frithiof R, Virhammar J, Rasmusson A, Rostami E, Kumlien E, Cunningham JL (2020) Autoimmune encephalitis presenting with acute excited catatonia in a 40-year-old male patient with Covid-19. medRxiv, doi:10.1101/2020.07.23.20160770
- [20] Katal S, Balakrishnan S, Gholamrezanezhad A (2020) Neuroimaging and neurologic findings in COVID-19 and other

coronavirus infections: A systematic review in 116 patients. *J Neuroradiol* **48**, 43-50.

- [21] Rubin DB, Danish HH, Ali AB, Li K, Larose S, Monk AD, Cote DJ, Spendley L, Kim AH, Robertson MS, Torre M, Smith TR, Izzy S, Jacobson CA, Lee JW, Vaitkevicius H (2019) Neurological toxicities associated with chimeric antigen receptor T-cell therapy. *Brain* 142, 1334-1348.
- [22] Tallantyre EC, Evans NA, Parry-Jones J, Morgan MPG, Jones CH, Ingram W (2020) Neurological updates: Neurological complications of CAR-T therapy. *J Neurol*, doi: 10.1007/s00415-020-10237-3
- [23] Muccioli L, Pensato U, Cani I, Guerra L, Provini F, Bordin G, Riccioli LA, Lodi R, Tinuper P, Bisulli F (2020) COVID-19-related encephalopathy presenting with aphasia resolving following tocilizumab treatment. *J Neuroimmunol* 349, 577400.
- [24] Kanberg N, Ashton NJ, Andersson L-M, Yilmaz A, Lindh M, Nilsson S, Price RW, Blennow K, Zetterberg H, Gisslén M (2020) Neurochemical evidence of astrocytic and neuronal injury commonly found in COVID-19. *Neurology* 95, e1754-e1759.
- [25] Reichard RR, Kashani KB, Boire NA, Constantopoulos E, Guo Y, Lucchinetti CF (2020) Neuropathology of COVID-19: A spectrum of vascular and acute disseminated encephalomyelitis (ADEM)-like pathology. Acta Neuropathol 140, 1-6.
- [26] Younger DS (2021) Postmortem neuropathology in COVID-19. Brain Pathol 31, 385-386.
- [27] Pilotto A, Masciocchi S, Volonghi I, Crabbio M, Magni E, De Giuli V, Caprioli F, Rifino N, Sessa M, Gennuso M, Cotelli MS, Turla M, Balducci U, Mariotto S, Ferrari S, Ciccone A, Fiacco F, Imarisio A, Risi B, Benussi A, Premi E, Focà E, Caccuri F, Leonardi M, Gasparotti R, Castelli F, Zanusso G, Pezzini A, Padovani A (2020) Clinical presentation and outcomes of severe acute respiratory syndrome coronavirus 2–related encephalitis: The ENCOVID Multicenter Study. J Infect Dis 223, 28-37.
- [28] Varga Z, Flammer AJ, Steiger P, Haberecker M, Andermatt R, Zinkernagel AS, Mehra MR, Schuepbach RA, Ruschitzka F, Moch H (2020) Endothelial cell infection and endotheliitis in COVID-19. *Lancet* 395, 1417-1418.
- [29] Kirschenbaum D, Imbach LL, Jane Rushing E, Frauenknecht KBM, Gascho R.T. D, Victor Ineichen B, Keller E, Kohler S, Lichtblau M, Reimann RR, Schreib K, Ulrich S, Steiger P, Aguzzi A, Frontzek K (2020) Intracerebral endotheliitis and microbleeds are neuropathological features of COVID-19. *Neuropathol Appl Neurobiol*, doi: 10. 1111/nan.12677
- [30] Paniz-Mondolfi A, Bryce C, Grimes Z, Gordon RE, Reidy J, Lednicky J, Sordillo EM, Fowkes M (2020) Central nervous system involvement by severe acute respiratory syndrome coronavirus-2 (SARS-CoV-2). J Med Virol 92, 699-702.
- [31] Janz DR, Abel TW, Jackson JC, Gunther ML, Heckers S, Ely EW (2010) Brain autopsy findings in intensive care unit patients previously suffering from delirium: A pilot study. *J Crit Care* 25, 538.e7-12.
- [32] Akins PT, Belko J, Uyeki TM, Axelrod Y, Lee KK, Silverthorn J (2010) H1N1 encephalitis with malignant edema and review of neurologic complications from influenza. *Neurocrit Care* 13, 396-406.
- [33] Sellner J, Taba P, Öztürk S, Helbok R (2020) The need for neurologists in the care of COVID-19 patients. *Eur J Neurol* 27, e31-e32.
- [34] Beghi E, Helbok R, Crean M, Chou SHY, McNett M, Moro E, Bassetti C, Jenkins T, Oertzen T, Bodini B, Marcerollo

A, Rakusa M, Soffietti R, Oreja-Guevara C, Bereczki D, Ozturk S, Pisani A, Sellner J, Taba P, Diliberto G, Leys D, Sauerbier A, Cavallieri F, Priori A, Zedde M (2020) The European Academy of Neurology COVID-19 registry (ENERGY): An international instrument for surveillance of neurological complications in patients with COVID-19. *Eur J Neurol*, doi: 10.1111/ene.14652

[35] Romoli M, Jelcic I, Bernard-Valnet R, García Azorín D, Mancinelli L, Akhvlediani T, Monaco S, Taba P, Sellner J (2020) A systematic review of neurological manifestations of SARS-CoV-2 infection: The devil is hidden in the details. *Eur J Neurol* 27, 1712-1726.