Challenging Cases in Urothelial Cancer: Case 33

Mark S. Soloway^{a,*}, Neil A. Abrahams^b and Nat Pinnar^b

^a Urologic Oncology, Memorial Physician Group, Division of Urology, Memorial Healthcare System, Aventura, FL, USA

Received 9 May 2024 Accepted 7 July 2024 Pre-press 29 July 2024 Published 23 October 2024

A 75 year old previously healthy woman was admitted to the hospital with a urinary tract infection which required one week admission. As part of the investigation, she had a CT scan of the abdomen and pelvis which revealed a mass in the anterior portion of the urinary bladder.

Her past medical history indicates only surgery for an ectopic pregnancy and a total abdominal hysterectomy for benign disease.

She smoked cigarettes for five years when she was in her 20 s.

She was seen as outpatient following recovery from the UTI and based upon the CT scan, she underwent flexible cystoscopy which revealed a solitary 3 cm tumor in the posterior portion of the bladder. It was thought to be confined to the surface. She was subsequently taken to the operating room where an uneventful transurethral resection of the bladder tumor was performed. The tumor was exophytic and papillary. It was thought to be confined to the urothelium. (Figs. 1-2). The impression was that this was a complete resection. (Fig. 3).

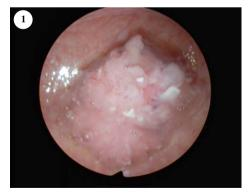

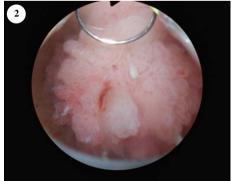

Figs. 1-2. Papillary solitary 3-4 cm tumor posterior wall.

At the time of cystoscopy urine was obtained for cytology and was negative for high-grade tumor cells. The resection specimen from the tumor indicated this to be a tubulovillous adenoma with high-grade dysplasia. (Figs. 4-5). There was no invasion.

^bDepartment of Pathology, Memorial Healthcare System, Aventura, FL, USA

^{*}Correspondence to: Mark S. Soloway, MD, Chief, Urologic Oncology, Memorial Physician Group, Division of Urology, Memorial Healthcare System, Aventura, FL, USA. E-mail: mssoloway@yahoo.com.

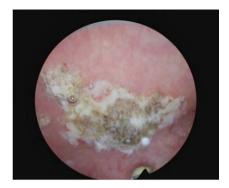

Fig. 3. Post TUR BT. Cauterized area post resection.

There was no muscle in the specimen.

Tubulovillous adenoma of the urinary bladder is similar to colorectal tubulovillous adenoma. A tubular/villous microscopic architecture is noted, with dysplastic epithelium showing nuclear pleomorphism, hyperchromasia, and elongated nuclei arranged in a pseudo stratified columnar fashion. Dysplasia maybe high-grade with the circular nuclei, nucleoli, loss of polarity, cribiform architecture and necrosis. Immunohistochemical staining demonstrates an intestinal-type phenotype. Thus, this lesion was positive for CDX2, CK20 and Villin-1.

One month after the initial TUR BT the patient had a flexible cystoscopy which indicated that there was tumor present at the previous site in the posterior wall of the bladder. An MRI confirmed a small 1.4 cm mass which suggested that this was a urachal tumor. (Figs. 6-8).

The patient subsequently underwent a robot assisted partial cystectomy with the resultant pathology once again indicating a tubulovillous adenoma with high-grade dysplasia and no invasive carcinoma. Margins were negative.

This is a very rare neoplasm and should be differentiated from an adenocarcinoma.

AUTHOR CONTRIBUTIONS

MSS contributed to the work conception, performance, analysis of data and writing; NAA and NP supplied the histology description and the photos of the pathology.

INFORMED CONSENT

Written informed consent for publication was obtained from the patients.

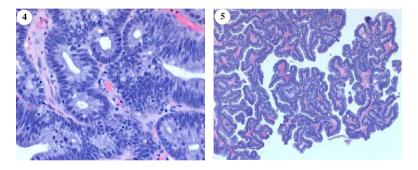

Figs. 4-5. Histology of the tubulovillous adenoma of the bladder. Description in the text.

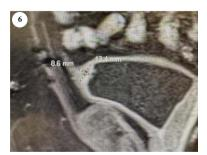

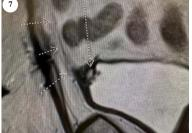

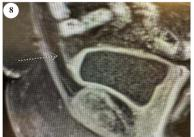

Figs. 6-8. Post initial TUR BT imaging indicating mass involving the urachus.

ETHICAL CONSIDERATIONS

CONFLICT OF INTEREST

The author has institutional review board approval for reviewing bladder cancer cases for outcome (MHS.2020.026).

MSS, NAA and NP have nothing to disclose.